# RESEARCH



Endocervical curettage for diagnosing high-grade squamous intraepithelial lesions or worse in women with type 3 transformation zone lesions: a retrospective, observational study

Bingrui Wei<sup>1</sup>, Qing Li<sup>2</sup>, Samuel Seery<sup>3</sup>, Youlin Qiao<sup>1</sup>, and Yu Jiang<sup>1\*</sup>

# Abstract

**Background** This study aimed to assess the value of endocervical curettage (ECC) in detecting high-grade squamous intraepithelial lesion or worse (HSIL+) in women with type 3 transformation zone (TZ3) lesions, and to identify the clinical characteristics of patients with TZ3 lesions who benefit most from ECC.

**Methods** This retrospective, multicenter study included 1,905 women with TZ3 lesions who attended cervical screening in one of seven tertiary hospitals in China between January 2020 and November 2021. All participants had received abnormal results and had been referred to colposcopy. Risk factors were identified through univariate and multifactorial logistic analyses.

**Results** In total, 20.5% (n = 391) of HSIL+ cases with TZ3 lesions had been diagnosed with biopsy and ECC. ECC detected 0.8% (n = 15) HSIL+ cases otherwise missed by biopsy alone. Multivariate analysis identified four factors which influenced detection performance. The probability of detecting HSIL+ with ECC is 2.653 (95% confidence interval [CI] 1.009–6.977) times greater in women aged 40–49 years and 2.545 (95% CI 0.965–6.716) times greater for those aged 50 years and older compared to those younger than 30 years. The probability of ASC-H (atypical squamous cells, cannot exclude high-grade squamous intraepithelial lesion) and HSIL cytologies were respectively 2.415 (95% CI 1.213–4.808) and 2.933 (95% CI 1.648–5.220) times higher than for NILM (negative for intraepithelial lesion or malignancy). Women with human papillomavirus 16/18 infections were 2.299 (95% CI 0.942–5.613) times more likely to be HSIL+. Precancerous lesions were 35.884 (95% CI 12.214–105.426) times more likely in women who had high-grade colposcopic impressions compared to those with normal impressions.

**Conclusions** ECC should be performed for patients with ASC-H or HSIL cytologies, human papillomavirus 16/18 infections, and for those with high-grade colposcopic impressions. This will increase the number of HSIL+ cases identified using biopsy by reducing the number of false negatives.

Keywords Cervical cancer, Colposcopy, Endocervical curettage, High-grade squamous intraepithelial lesion

\*Correspondence: Yu Jiang jiangyu@pumc.edu.cn Full list of author information is available at the end of the article



© The Author(s) 2023. **Open Access** This article is licensed under a Creative Commons Attribution 4.0 International License, which permits use, sharing, adaptation, distribution and reproduction in any medium or format, as long as you give appropriate credit to the original author(s) and the source, provide a link to the Creative Commons licence, and indicate if changes were made. The images or other third party material in this article are included in the article's Creative Commons licence, unless indicated otherwise in a credit line to the material. If material is not included in the article's Creative Commons licence and your intended use is not permitted by statutory regulation or exceeds the permitted use, you will need to obtain permission directly from the copyright holder. To view a copy of this licence, visit http://creativecommons.org/licenses/by/4.0/. The Creative Commons Public Domain Dedication waiver (http://creativecommons.org/publicdomain/zero/1.0/) applies to the data made available in this article, unless otherwise stated in a credit line to the data.

# Background

Cervical cancer is the sixth most common malignancy and eighth most common cause of cancer-related mortality in Chinese women, with 119,300 new cases and 59,060 deaths from cervical cancer in 2020. This represents 5% of all female cancer-related deaths in China and both indicators highlight a continuous upward trajectory over the past five years [1]. Early interventions in cervical cancer development rely on adequate, accurate, and efficient screening. The current gold standard for cervical cancer diagnosis in patients with abnormal cytologies or with human papillomavirus (HPV) is colposcopic tissue removal from lesions and histopathological testing. However, for between 2-12% of women with transformation zone type 3 (TZ3) lesions, atrophy analysis and conventional lesion-directed ectocervical biopsies fail to detect occult lesions in the cervical canal [2-4]. Undiagnosed occult lesions can progress rapidly and can have dire consequences.

At present, endocervical curettage (ECC) is generally only used in clinical practice for adjunctive biopsies when part or all of the TZ is not visible. However, in China, there are no consistent indications for screening highrisk subgroups. In fact, many Chinese clinicians perform ECC simply to avoid missing HSIL + cases, despite knowing that not all women will benefit from the procedure. The value of ECC in HSIL+detection remains controversial, with a detection rate of only 1-9.3% observed in previous studies [4, 5]. ECC is also invasive, and repeated pulling and scraping in the cervical canal can be painful for patients and reduce the likelihood of attending follow-up appointments [6-8]. Additionally, specimen cosistency obtained by ECC is only moderate ( $\kappa = 0.52$ ) [9] and interobserver agreement is poor [10]. Numerous studies have also found that CIN2+ is more prevalent in women with TZ3 lesions, compared to those without (8-27% vs 1.3-12%) however, this is only when colposcopy is satisfactory [9, 11, 12]. The aim of this study was to determine whether the detection performance and ECC accuracy are sufficiently high for TZ3 lesion cases to outweigh the disadvantages.

# Methods

# Study design

Data were retrospectively collected from electronic medical records of women who underwent colposcopic examination with ECC and biopsy for abnormal cervical screening results at any of seven tertiary hospitals in mainland China. This sample was collected from January 2020 and to November 2021. Abnormal screenings were defined according to positive HPV test results and/or with positive cytologies. Only patients who had received HPV testing, cytology, colposcopy, biopsy, or ECC were enrolled.

Those with a history of a cervical procedure (i.e. ablation or cryotherapy); previous gynecological surgeries such as electrosurgical loop excision, cold knife conization, or hysterectomy; a history of pelvis radiotherapy; nondiagnostic or inadequate sampling; incomplete information; pregnancy; or known human immunodeficiency virus infection were excluded from participating. A subgroup of patients with TZ3 lesions was selected for analysis.

Demographics and clinical characteristics for all eligible women were collected and included age, gravidity, parity, menopausal status, cytologies, HPV status, colposcopic impressions, and lesion size. The study was approved by the Institutional Review Board of the Chinese Academy of Medical Sciences and Peking Union Medical College (approval number, CAMS & PUMC-IEC-2022–022) and performed in accordance with the tenets of the Declaration of Helsinki. The requirement for written informed consent was waived because this was a retrospective observational study and data were anonymized.

# Cytology and HPV testing

Cytology was performed using the liquid-based Thin-Prep test. In brief, this test is performed by introducing a cell brush into the external cavity and scraping cells from the exocervix and endocervix. The cells are then placed on a smear slide and fixed. Cytology results were classified into one of the following five categories, according to the Bethesda System [13]: NILM, ASC-US (atypical squamous cells of unknown significance), LSIL (low-grade squamous intraepithelial lesion), ASC-H (atypical squamous cells, cannot exclude high-grade squamous intraepithelial lesion), or HSIL+(high-grade squamous intraepithelial lesion and/or squamous cervical carcinoma). HPV status is defined as HPV 16/18, non-16/18 HR-HPV, or negative. HPV tests method are not described in detail because this was not deemed pertinent to this study.

### Colposcopy/ECC and biopsy procedures

Colposcopy was used to check for tiny lesions on the superficial layer of the cervix that cannot be seen by the naked eye. A digital colposcope was used to enlarge the vagina mucosa and cervix. Any changes in its surface morphology and terminal vascular network can be was digitally processed. Colposcopic examination was used to assess TZ type of (i.e. TZ1, visible; TZ2, partially visible; or TZ3, not visible) and to obtain a colposcopic impression (normal/benign, low-grade, or high-grade). Lesion

area was categorized according to size as < 1/3, 1/3–2/3, or > 2/3.

All abnormalities detected on colposcopy were biopsied directly. If necessary, ECC was performed after cervical biopsy using a Kevorkian curette. ECC and biopsy results were classified as normal, LSIL, HSIL, or invasive cancer according to the Lower Anogenital Squamous Terminology system [14]. The worst grade lesion present was considered the final diagnosis. HSIL+ cases included HSIL and invasive cancers and the remainder were <HSIL. Pathological diagnosis based on ECC was reviewed by two experienced local pathologists working independently, with any disagreements were resolved through discussion.

# Statistical analysis

Supplement 1 outlines hows quantitative and categorical variables were dealt with and how coding was conducted for each group. Accuracy was calculated as the overall consistency of histological diagnosis between biopsy and ECC. HSIL+ diagnostic yield by biopsy was defined as HSIL+ cases that would have been detected by cervical biopsy but missed by ECC alone. HSIL+ diagnostic yield by biopsy and ECC was defined as HSIL+ cases that would have been detected by ECC and cervical biopsy. HSIL+ diagnostic yield by ECC was defined as

HSIL+ cases that would have been detected by ECC but missed by cervical biopsy alone. Univariate and multivariate analyses were performed using standard chi-squared tests and logistic regression with an enter approach to assess independent risk factors for HSIL+, which are reported as odds ratios (ORs) with 95% confidence intervals (CIs).

Values were stratified for each of these five indicators, according to risk factors identified. Group distributions are represented and compared with histograms. Statistical analysis was performed using SPSS software (version 25.0) and EXCEL (version 2016). All *p*-values were two-sided with the threshold for statistical significance set at 0.05.

# Results

### Study population and data characteristics

Data from 4,501 patients with complete, detailed ECC and biopsy records were initially considered. 352 were excluded due to incomplete information. 1,905 eligible women with TZ3 lesions were included and analysed according to our predefined selection criteria. Among ECC diagnosis, 91.8% (n=1,748) were <HSIL and 8.2% (n=157) were HSIL+. Among biopsy diagnosis, 80.3% (n=1,529) were <HSIL and 19.7% (n=376) were HSIL+ (Fig. 1).

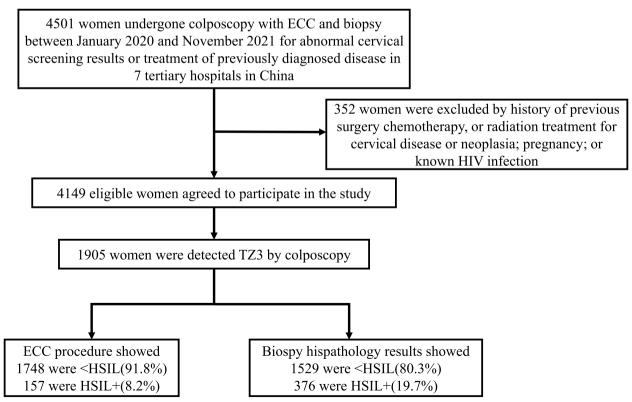

Fig. 1 Flow chart of the participants inclusion and exclusion

 Table 1 Demographics and clinical characteristics of study population

Characteristics	Ν	%
Total	1905	100
Age (years)		
<30	152	8.0
30–39	536	28.1
40–49	586	30.8
>50	631	33.1
Gravidity		
0	100	5.2
1–3	1369	71.9
>3	436	22.9
Parity		
0	173	9.1
1–2	1527	80.1
>2	205	10.8
Menopause		
No	1340	70.3
Yes	565	29.7
Cytology		
NILM	619	32.5
ASC-US	654	34.3
LSIL	336	17.7
ASC-H	120	6.3
HSIL	176	9.2
HPV status		
Negative	160	8.4
Non-16/18 hrHPV	1099	57.7
HPV16/18	646	33.9
Colposcopic impressions		
Normal/benign	381	20.0
Low-grade	1171	61.5
High-grade	353	18.5
Size of lesion		
< 1/3	460	24.2
1/3-2/3	1351	70.9
> 2/3	94	4.9
ECC		
<hsil< td=""><td>1748</td><td>91.8</td></hsil<>	1748	91.8
HSIL+	157	8.2
Biopsy		
<hsil< td=""><td>1529</td><td>80.3</td></hsil<>	1529	80.3
HSIL+	376	19.7

Abbreviations: *NILM* negative for intraepithelial lesion or malignancy, *ASC-US* atypical squamous cells of undetermined significance, *LSIL* low-grade squamous intraepithelial lesion, *ASC-H* atypical squamous cells which did not exclude high grade squamous intraepithelial lesion, *HSIL* high-grade squamous intraepithelial lesion, *hr-HPV* high-risk human papillomavirus, *<HSIL* included normal and *LSIL* HSIL+ included HSIL and invasive cancers. *ECC* endocervical curettage

Table 1 provides demographic and clinical characteristics for participants. 71.9% (n = 1,369) of the women had 1–3 pregnancies. 80.1% (n = 1,527) had given birth once or twice, and 70.3% (n = 1,340) were considered premenopausal. The most common cytological results were NILM (32.5%; n = 619) and AS-CUS (34.3%; n =654). Additionally, 33.9% (n = 646) of this sample had HPV 16/18 infections and 57.7% (n = 1,099) had other types of HPV infection. The colposcopic impression was high-grade in 18.5% (n = 353) and low-grade in 61.5% (n =1,171). Most of this sample i.e. 70.9% (n = 1,351) were in the 1/3–2/3 lesion area subgroups.

### HSIL + diagnosis with biopsy and ECC

Table 2 compares pathological results for ECC and lesion-directed biopsies. In all women with TZ3 lesions, 7.4% (n=142) HSIL+cases were detected by both ECC and biopsy. 12.3% (n=234) HSIL+cases detected by biopsy but missed by ECC alone. 20.5% (n=391) HSIL+cases were detected by ECC and biopsy totally. The 0.8% (n=15) of HSIL+cases were missed by biopsy alone but were detected when biopsy was applied with ECC.

# Risk factors for HSIL + detected by ECC

The women diagnosed HSIL+by ECC were stratified by age, cytology, HPV status, colposcopic impression, and lesion area (Table 3) for identification of risk factors. Significant differences in growth trends were found across subgroups (p < 0.05). Logistic regression analysis showed that the risk of detection of HSIL+ was higher in women aged 40-49 years (OR 2.653, 95% CI 1.009-6.977) and those older than 50 years (OR 2.545, 95% CI 0.965-6.716) than in those aged younger than 30 years. There was a higher risk of ASC-H cytology (OR 2.415, 95% CI 1.213-4.808) and HSIL cytology (OR 2.933, 95% CI 1.648-5.220) than of NILM. Women with HPV 16/18 infection were at higher risk of HSIL+than those who were HPV 16/18-negative (OR 2.299, 95% CI 0.942-5.613). Patients with a high-grade colposcopic impression were more likely to be diagnosed with a precancerous lesion than those with a normal colposcopic impression (OR 35.884, 95% CI 12.214-105.426).

### Stratification of HSIL+ diagnostic yield by ECC only

Figure 2 shows the results for HSIL+ detected by ECC and biopsy when stratified by age group, cytology, HPV status, colposcopic impression, and lesion area. ECC detected HSIL+ in 0.8% (n=15) of the 1,905 cases. This means, 125 ECCs needed to be performed to identify one case of HSIL+ that would not have been identified by colposcopically directed biopsy. However, ECC based HSIL+ diagnostics yield rates ranging from 0.0%

### Table 2 The performance of ECC and biopsy for detecting HSIL+

Histopathology diagnosis by ECC	Biopsy Histopathology diagnosis			
	<hsil< th=""><th>HSIL+</th><th>Total</th></hsil<>	HSIL+	Total	
<hsil< td=""><td>1514 (79.5%)</td><td>234 (12.3%)</td><td>1748 (91.8%)</td></hsil<>	1514 (79.5%)	234 (12.3%)	1748 (91.8%)	
HSIL+	15 (0.8%)	142 (7.4%)	157 (8.2%)	
Total	1529 (80.3%)	376 (19.7%)	1905 (100%)	
	<sup>a</sup> HSIL+ diagnostic yield by biopsy <sup>b</sup> HSIL+ diagnostic yield by both k <sup>c</sup> HSIL+ diagnostic yield by ECC 1 <sup>d</sup> HSIL+ diagnostic yield totally (3:	biopsy and ECC 142/10905 = 7.4% 5/1905 = 0.8%		

Abbreviation: ECC endocervical curettage, <HSIL included normal and LSIL HSIL+ included HSIL and invasive cancers

<sup>a</sup> HSIL+ diagnostic yield by biopsy: HSIL+ cases that would have been detected by biopsy but missed by ECC alone

<sup>b</sup> HSIL+ diagnostic yield by both biopsy and ECC: Cases that ECC and biopsy results are HSIL+

<sup>c</sup> HSIL+ diagnostic yield by ECC: HSIL+ cases that would have been detected by ECC but missed by biopsy alone

<sup>d</sup> HSIL+ diagnostic yield totally: HSIL+ cases that would have been detected by ECC and biopsy

### Table 3 Risk factors of ECC in detecting HSIL+

Subgroups	ECC diagnosis		Univariate		Multivariate	
	HSIL+ ( <i>n</i> = 157)	<hsil (n=1748)</hsil 	OR (95%CI)	Р	OR (95%CI)	Ρ
Age (years)						
< 30	6	146			Reference	
30–39	36	500	1.752 (0.724–4.240)	0.214	1.539 (0.574–4.125)	0.392
40–49	56	530	2.571 (1.086–6.086)	0.032	2.653 (1.009–6.977)	0.048
> 50	59	572	2.510 (1.063-5.927)	0.036	2.545 (0.965–6.716)	0.059
Cytology						
NILM	30	589			Reference	
ASC-US	23	631	0.716 (0.411-1.246)	0.237	0.897 (0.483-1.665)	0.340
LSIL	11	325	0.665 (0.329–1.344)	0.255	0.839 (0.388-1.816)	0.835
ASC-H	26	94	5.430 (3.076–9.588)	0.000	2.415 (1.213-4.808)	0.011
HSIL	67	109	12.068 (7.493–19.437)	0.000	2.933 (1.648–5.220)	0.000
HPV status						
Negative	7	153			Reference	
Non-16/18 hrHPV	48	1051	0.998 (0.444-2.246)	0.997	0.898 (0.362-2.229)	0.743
HPV16/18	102	544	4.098 (1.866-8.999)	0.000	2.299 (0.942-5.613)	0.001
Colposcopic impression	ons					
Normal/benign	4	377			Reference	
Low-grade	24	1147	1.972 (0.680–5.720)	0.211	2.523 (0.838–7.598)	0.064
High-grade	129	224	54.278 (19.795–148.832)	0.000	35.884 (12.214–105.426)	0.000
Size of lesion						
< 1/3	32	428			Reference	
1/3-2/3	104	1247	1.115 (0.739–1.683)	0.602	0.557 (0.328–0.947)	0.378
> 2/3	21	73	3.848 (2.104-7.037)	0.000	1.249 (0.567-2.751)	0.072

Abbreviation: ECC endocervical curettage, OR odds ratio, NILM negative for intraepithelial lesion or malignancy, ASC-US atypical squamous cells of undetermined significance, LSIL low-grade squamous intraepithelial lesion, ASC-H atypical squamous cells which did not exclude high grade squamous intraepithelial lesion, HSIL high-grade squamous intraepithelial lesion, her HPV high-risk human papillomavirus

to 3.4% in various risk subgroups. In the following risk subgroups, ECC can benefit more people. The rate of HSIL+diagnosed by ECC alone increased to 1.3%

(8/631) in women over 50 years of age. The highest yield of HSIL+ from ECC was observed in women with HSIL cytology of 3.4% (6/176) and high-grade impression



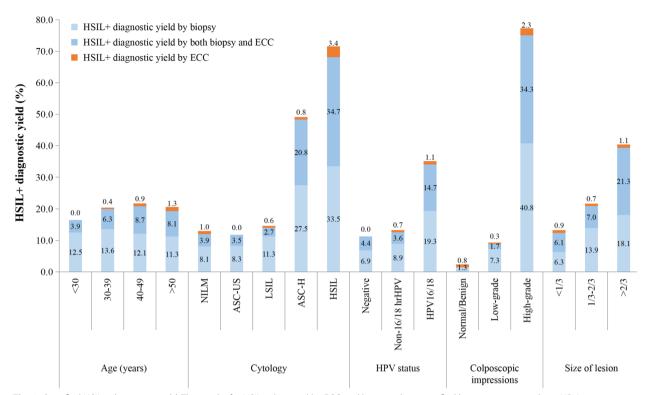

**Fig. 2** Stratified HSIL+ diagnostic yield. The results for HSIL+ detected by ECC and biopsy when stratified by age group, cytology, HPV status, colposcopic impression, and lesion area. Abbreviation: ASC-US: atypical squamous cells of undetermined significance; ASC-H: atypical squamous cells that cannot exclude high grade squamous intraepithelial lesion; ECC: endocervical curettage; HSIL: high-grade squamous intraepithelial lesion; or worse; <HSIL included normal and low-grade squamous intraepithelial lesion; HPV: human papillomavirus; LSIL: low-grade squamous intraepithelial lesion; NILM: negative for intraepithelial lesions or malignancy; TZ: transformation zone; HSIL + diagnostic yield by biopsy: HSIL+ cases that would have been detected by biopsy but missed by ECC alone. HSIL+ diagnostic yield by both biopsy and ECC: Cases that ECC and biopsy results are HSIL+. HSIL+ diagnostic yield by ECC: HSIL+ cases that would have been detected by ECC and biopsy alone. HSIL+ diagnostic yield totally: HSIL+ cases that would have been detected by ECC and biopsy

of 2.3% (8/353). The HSIL+ diagnostic yield by ECC in women with HPV16/18 infection was 1.1% (7/646), and in non-16/18 hrHPV group, 0.7% (8/1099) additional HSIL+ cases were detected by ECC. ECC procedure done in the lesion area > 2/3 population detected up to 1.1% (1/94) of HSIL+ cases which we also missed when using biopsy alone.

# Discussion

ECC is often used as an adjunct to biopsy to diagnose HSIL+ in women with TZ3 lesions who have cervical canal atrophy, and sometimes to detect occult lesions that are difficult to observe with a colposcope. However, the value of ECC as a complementary test in the clinical setting has been controversial. The purpose of this study was to identify women with TZ3 lesions who would benefit most from ECC for HSIL+ and to assess the advantages of this test. Analysis of data from 1,905 women whose ECC and biopsy information was clear revealed that routine ECC following biopsy detected 20.5% of the HSIL+ cases. The HSIL+ diagnostic yield associated with ECC was 0.8% which suggests that to detect one additional HSIL+case, missed by biopsy, would require screening of 125 women. This means, many women would be subjected to the protracted pain and discomfort associated with unnecessary ECC procedures. Therefore, it would be unwise to perform ECC in all women with abnormal cytology or HPV test results, and a high-risk group should be selected.

Stratified results suggest that age, cytology, HPV status and colposcopic impressions are risk factors for HSIL+ detection with ECC. HSIL cytology, HPV 16/18 infections, and a high-grade colposcopic impression favourably impacted the detection rate in middle-aged and older women. Specifically, we found that ECC detection of HSIL+ was more likely in women over 50 years of age and those aged 40–49 years compared to those younger than 30 years. This finding reflects the agerelated decrease in hormone levels and atrophy of the cervical canal to the point where part of all of the TZs become invisible. This is consistent with the findings of Schneider et al. [15] and Shepherd et al. [16], who found that ECC was of most benefit to women older than 50 years, in terms of decreasing the incidence of cervical cancer and mortality. In the latest standarizing colposcopy guidelines, it is suggested to American practitioners that all patients over 40 years old should initially choose cervical curettage [8]. However, there is still no united view of the cut-off age and studies of more varied ethnicities are required to understand this.

In our study, the cytological subgroups of HSIL and ASC-H were the recommended group for doing the ECC procedure compared to normal cytological women. Poomtavorn et al. also concluded that ECC should not be performed in women with ASC-US or LSIL in view of the extremely small risk of HSIL+[17]. In our study, Multivariate analysis revealed that the probability of diagnosing HSIL+with ECC was approximately twice as much in women who were HPV 16/18-positive compared to those who were HPV 16/18-negative. The risk for those with non-16/18 but high-risk HPV cases was 0.898. HPV 16/18 infection has been found in 70% of women with invasive precancerous lesions [18, 19]; however, 13 HPV subtypes are carcinogenic when non-16/18 high-risk HPV is included [20, 21]. We also found that seven of 160 patients who were HPV-negative had HSIL according to ECC. 11 of the 234 with HSIL detected by biopsy, were HPV-negative. This evidence supports the notion that HPV detection alone increases the number of missed diagnoses. Bogani et al's research illustrates the universality of high-grade cervical lesion in 15% of high-risk-HPV-negative patients after conization [22].

Colposcopic impressions revealed HSIL+ in 36 times as many instances in severely ill women compared to healthy individuals. These findings suggest that when screening a large group of women, cytological AS-CUS, negative HPV status, and a low-grade colposcopic impressions for women younger than 30 years of age may help prevent unnecessary flesh contusions. Furthermore, they suggest a need to incorporate these prognostic factors into a convenient risk assessment tool for accurate, precise, and standardized quantitative clinical decisionmaking. The five-factor nomogram developed by Li et al. was found to have a high degree of discrimination and calibration and performed well in terms of utility in an internal and external validation set of 2,088 patients [23].

In previously reported studies, the rate of detection of HSIL+ by ECC has ranged widely from 1.1% to 18.5% [4, 5, 24]. In our present study, the additional detection rate was 0.8%, which is comparable with the figure of 0.6% in another Chinese study [25]. The variable detection rates could reflect use of different study endpoints and patient populations. The majority of the women in our study visited a clinic rather than a screening facility, and the characteristics of CIN2 lesions, are frequently constrained,

small, and have low reproducibility, making a diagnosis uncertain and challenging. Given this low homogeneity restriction, integrating techniques into ECC may be a viable option to bring clarity to diagnostic classification. Shah et al. applied p16/Ki67 dual stain to 58 ECC specimens and diagnosed 18 additional cases of HSIL [26]. Maximiliano et al. attempted to overcome the drawbacks associated with the sparseness of ECC tissue using cell concentration methods, which may be a suitable strategy for qualitative improvement of the sensitivity of ECC and its diagnostic value [27]. Furthermore, Rubesa-Mihaljevic et al. found ECC sensitivity was higher for samples with abundant materials compared to samples with relatively few [28]. Uses of inexpensive and less painful sampling instruments to increase the rate of satisfactory specimen and reduce the reliance on senior physicians are additional ways of increasing patients' compliance with procedures and improving lesion detection rates [29]. These measures will not only help to increase the accuracy of ECC but also make it possible for clinical examinations to be effectively integrated in low-income and middleincome countries with limited resources, striking a balance between the costs of clinical examinations and the availability of experienced practitioners.

Without high-risk population screening, only 0.8% (15/1905) of the women in the current study had TZ3 lesions, which resulted in an unsatisfactory overall gain. However, this figure increased to 3.4% in the subgroup with cytological HSIL and to 2.3% in the subgroup with low-grade colposcopy impressions. Following a Chinese study, only four additional cases of HSIL+were detected by ECC, all of whom were in patients aged at least 40 years and with TZ3 lesions [30]. Gage et al. reported an additional detection rate of 5.4% (132/2433) in all cases with CIN2+pathology when ECC was used and observed that the less visible the TZ, the higher the additional cytology detection rate [4]. This suggests that colposcopists should concentrate on older but still accurate colposcopy impressions when assessing patients with TZ3 lesions. A supplemental ECC method should therefore be used to clarify diagnosis if lesion level in the visible area is not compatible with the risk assessment based on screening findings. This is also in line with the most recent American Society of Colposcopy and Cervical Pathology recommendations, which state that ECC is preferable for non-pregnant women in whom colposcopy is insufficient and there is a slight risk of morbidity but no obvious lesion [31].

In addition to use of ECC for diagnosis, some guidelines suggest large loop excision of the transformation zone (LLETZ) in patients with TZ3 and abnormal cytological results to remove all the transformed areas (not just the diseased portions) and the cervical canal with sufficient length to ensure that there is no diseased tissue within at least 2-3 mm from the cutting edge and remove all the recesses in the transformed areas to reduce the risk of missed diagnosis [31]. A previous study found that diagnostic LLETZ detected six cases of CIN2+in 40 patients with persistent HPV infection and normal cytology that were not found by biopsy, giving a detection rate of 15% [32]. Another study reported that 25% (n = 6) of 24 women with HPV-positive/normal cytology who underwent diagnostic conization for TZ3 had CIN2+[33]. Moreover, preoperative diagnosis by conization protects against recurrence after radical hysterectomy [34, 35]. It is noteworthy that an ECC abnormality is an independent risk factor for residual disease after LLETZ [35, 36]. However, the latest guidelines stipulate that if a subsequent resection is planned, the sampling device should not be placed in the cervical canal [8]. Therefore, attention should be paid to the results of ECC, follow-up monitoring should be strengthened, and risk factors should be considered in the selection of individualized diagnostic and treatment methods, which may play an active role in cervical intraepithelial neoplasia and residual tumors after surgery.

This study's biggest strength is that it adds to the evidence regarding the value of ECC for women with TZ3 lesion, patients since they had the highest rate of HSIL+ discovery. Our results in a large research population drawn from seven provinces in China underscore the abuse risk of ECC. However, the study has some limitations. First, this study was retrospective so the possibility of bias in the data cannot be excluded. Second, the majority of the study population in this study was middle-aged and older women with TZ3 lesion, with only a small number of young women in the specific population.

# Conclusion

This study was performed in an effort to improve the rate of detection of HSIL+ in women with TZ3 lesions without subjecting these women to unnecessary discomfort. We identified high-risk groups in whom ECC is warranted, namely, middle-aged and elderly women with a high-grade colposcopic impression, high-grade cytology, and HPV 16/18 infection. These findings may reduce the number of missed occult HSIL+ cases and adds to the evidence base related to the use of ECC in clinical practice.

### Abbreviations

ASC-US	Atypical squamous cells of undetermined significance
ASC-H	Atypical squamous cells that cannot exclude high grade
	squamous intraepithelial lesion
CI	Confidence intervals
CAMS & PUMC	Chinese Academy of Medical Sciences and Peking Union
	Medical College
ECC	Endocervical curettage

HSIL	High-grade squamous intraepithelial lesion
HSIL+	High-grade squamous intraepithelial lesions or
	worse; <hsil and="" included="" low-grade="" normal="" squamous<="" td=""></hsil>
	intraepithelial lesion
HPV	Human papillomavirus
IRB	Institutional review board
LSIL	Low-grade squamous intraepithelial lesion
LAST	Lower Anogenital Squamous Terminology
NILM	Negative for intraepithelial lesions or malignancy
OR	Odds ratio
TZ	Transformation zone

# **Supplementary Information**

The online version contains supplementary material available at https://doi.org/10.1186/s12905-023-02297-0.

Additional file 1:

#### Acknowledgements

The authors would like to thank all the participating hospitals for their involvement and support.

### Authors' contributions

Concept and design: Yu Jiang, and Youlin Qiao Drafting of the manuscript, acquisition, analysis, or interpretation of data: Bingrui Wei, Qing Li, Samuel Seery, Yu Jiang and Youlin Qiao Critical revision of the manuscript for important intellectual content: All authors Administrative, technical, or material support: Yu Jiang, and Youlin Qiao. Each author was involved in this research and approved the final. The author(s) read and approved the final manuscript.

### Funding

This study was supported by CAMS Innovation Fund for Medical Sciences (CAMS 2021-12M-1–004).

#### Availability of data and materials

The datasets generated and/or analyzed during the current study are not publicly available due personal information protection, patient privacy regulation, and medical institutional data regulatory policies, etc., but are available from the corresponding author on reasonable request and with permission of the Chinese Academy of Medical Sciences and Peking Union Medical College data sharing committee.

### Declarations

### Ethics approval and consent to participate

The study was approved by the Institutional Review Board of the Chinese Academy of Medical Sciences and Peking Union Medical College (No. CAMS & PUMC-IEC-2022–022) and performed in accordance with the tenets of the Declaration of Helsinki. The requirement for written informed consent was waived in view of the retrospective observational nature of the research and anonymity of the data, which was approved by the Institutional Review Board of the Chinese Academy of Medical Sciences and363Peking Union Medical College.

#### **Consent for publication**

Not applicable.

#### Competing interests

The authors declare that they have no conflicts of interest.

#### Author details

<sup>1</sup>Department of Epidemiology and Biostatistics, School of Population Medicine and Public Health, Chinese Academy of Medical Sciences and Peking Union Medical College, Beijing 100730, China. <sup>2</sup>Diagnosis and Treatment for Cervical Lesions Center, Shenzhen Maternity and Child Healthcare Hospital, Shenzhen 518028, China. <sup>3</sup>Faculty of Health and Medicine, Division of Health Research, Lancaster University, Lancaster LA1 4YW, UK. Received: 21 November 2022 Accepted: 21 March 2023 Published online: 09 May 2023

### References

- 1. Zheng R, Zhang S, Zeng H, Wang S, Sun K, Chen R, Li L, Wei W, He J. Cancer incidence and mortality in China, 2016. J Natl Cancer. 2022;2(1):1–9.
- Pretorius RG, Zhang WH, Belinson JL, Huang MN, Wu LY, Zhang X, Qiao YL. Colposcopically directed biopsy, random cervical biopsy, and endocervical curettage in the diagnosis of cervical intraepithelial neoplasia II or worse. Am J Obstet Gynecol. 2004;191(2):430–4.
- Pretorius RG, Belinson JL, Burchette RJ, Hu S, Zhang X, Qiao YL. Regardless of skill, performing more biopsies increases the sensitivity of colposcopy. J Low Genit Tract Dis. 2011;15(3):180–8.
- Gage JC, Duggan MA, Nation JG, Gao S, Castle PE. Detection of cervical cancer and its precursors by endocervical curettage in 13,115 colposcopically guided biopsy examinations. Am J Obstet Gynecol. 2010;203(5):481. e1-9.
- Hu SY, Zhang WH, Li SM, Li N, Huang MN, Pan QJ, Zhang X, Han Y, Zhao FH, Chen W. Pooled analysis on the necessity of random 4-quadrant cervical biopsies and endocervical curettage in women with positive screening but negative colposcopy. Medicine (Baltimore). 2017;96(17):e6689.
- Tate KM, Strickland JL. A randomized controlled trial to evaluate the use of the endocervical brush after endocervical curettage. Obstet Gynecol. 1997;90(5):715–7.
- Church L, Oliver L, Dobie S, Madigan D, Ellsworth A. Analgesia for colposcopy: double-masked, randomized comparison of ibuprofen and benzocaine gel. Obstet Gynecol. 2001;97(1):5–10.
- Massad LS, Perkins RB, Naresh A, Nelson EL, Spiryda L, Gecsi KS, Mulhem E, Kostas-Polston E, Zou T, Giles TL. Colposcopy standards: guidelines for endocervical curettage at colposcopy. J Low Genit Tract Dis. 2023;27(1):97–101.
- Zahn CM, Rao L, Olsen C, Whitworth SA, Washington A, Crothers BA. Reproducibility of endocervical curettage diagnoses. Obstet Gynecol. 2011;118(2 Pt 1):240–8.
- Driggers RW, Zahn CM. To ECC or not to ECC: the question remains. Obstet Gynecol Clin North Am. 2008;35(4):583–97.
- Rose JD, Byun SY, Sims SM, Davis JD. The utility of endocervical curettage: does routine ECC at the time of colposcopy for low-grade cytologic abnormalities improve diagnosis of high-grade disease? Am J Obstet Gynecol. 2012;206(6):530.e1-3.
- Pretorius RG, Belinson JL, Peterson P, Burchette RJ. Which colposcopies should include endocervical curettage? J Low Genit Tract Dis. 2015;19(4):278–81.
- Solomon D, Davey D, Kurman R, Moriarty A, O'Connor D, Prey M, Raab S, Sherman M, Wilbur D, Wright TJ. The 2001 Bethesda system: terminology for reporting results of cervical cytology. JAMA. 2002;287(16):2114–9.
- Cree IA, White VA, Indave BI, Lokuhetty D. Revising the WHO classification: female genital tract tumours. Histopathology. 2020;76(1):151–6.
- Schneider P, von Orelli S, Roos M, Leo C, Fink D, Wyss P. The value of endocervical curettage after conization for cervical intraepithelial neoplasia. Ann Diagn Pathol. 2012;16(4):245–9.
- Shepherd JP, Guido R, Lowder JL. Should endocervical curettage routinely be performed at the time of colposcopy? a cost-effectiveness analysis. J Low Genit Tract Dis. 2014;18(2):101–8.
- Poomtavorn Y, Suwannarurk K, Thaweekul Y, Maireang K. Diagnostic value of endocervical curettage for detecting dysplastic lesions in women with atypical squamous cells of undetermined significance (ASC-US) and low grade squamous intraepithelial lesion (LSIL) Papanicolaou smears. Asian Pac J Cancer Prev. 2014;15(8):3461–4.
- Cogliano V, Baan R, Straif K, Grosse Y, Secretan B, El GF. Carcinogenicity of human papillomaviruses. Lancet Oncol. 2005;6(4):204.
- Giorgi-Rossi P, Franceschi S, Ronco G. HPV prevalence and accuracy of HPV testing to detect high-grade cervical intraepithelial neoplasia. Int J Cancer. 2012;130(6):1387–94.
- Kelly H, Weiss HA, Benavente Y, de Sanjose S, Mayaud P. Association of antiretroviral therapy with high-risk human papillomavirus, cervical intraepithelial neoplasia, and invasive cervical cancer in women living with HIV: a systematic review and meta-analysis. Lancet HIV. 2018;5(1):e45–58.

- Calagna G, Maranto M, Paola C, Capra G, Perino A, Chiantera V, Cucinella G. "Secondary prevention" against female HPV infection: literature review of the role of carrageenan. Expert Rev Anti Infect Ther. 2020;18(9):865–74.
- Bogani G, Sopracordevole F, Di Donato V, Ciavattini A, Ghelardi A, Lopez S, Simoncini T, Plotti F, Casarin J, Serati M. High-risk HPV-positive and -negative high-grade cervical dysplasia: analysis of 5-year outcomes. Gynecol Oncol. 2021;161(1):173–8.
- Li Y, Luo H, Zhang X, Chang J, Zhao Y, Li J, Li D, Wang W. Development and validation of a clinical prediction model for endocervical curettage decision-making in cervical lesions. BMC Cancer. 2021;21(1):804.
- Diedrich JT, Felix JC, Lonky NM. Contribution of exocervical biopsy, endocervical curettage, and colposcopic grading in diagnosing high-grade cervical intraepithelial neoplasia. J Low Genit Tract Dis. 2016;20(1):52–6.
- Song Y, Zhao YQ, Li L, Pan QJ, Li N, Zhao FH, Chen W, Zhang X, Qiao YL. A retrospective analysis of the utility of endocervical curettage in screening population. Oncotarget. 2017;8(30):50141–7.
- Shah AA, Jeffus SK, Zhao Z, Stoler MH, Stelow EB. Adjunct p16(INK4a) immunohistochemistry aids the detection of high-grade squamous intraepithelial lesions in endocervical curettage specimens. Am J Clin Pathol. 2014;141(3):342–7.
- Ramia DCM, Jou D, Chen Y, Hecht JL, VanderLaan PA, Chen AL. Impact of a modified histogel method for processing endocervical curettage specimens on diagnostic yield. Am J Clin Pathol. 2021;155(1):141–7.
- Rubesa-Mihaljevic R, Vrdoljak-Mozetic D, Dinter M, Versa OD, Stemberger-Papic S, Klaric M. Diagnostic three slides pap test compared to punch biopsy and endocervical curettage in confirmed HSIL+ diagnosis. Diagnostics (Basel). 2021;11(6):942.
- Diedrich JT, Rathore S, Bentz JS. Comparison of tissue yield using frictional fabric brush versus sharp curettage for endocervical curettage. J Low Genit Tract Dis. 2017;21(4):304–6.
- MI Lan ZJZD. Role of ECC in detection of HSIL+ under comprehensive colposcopy and multi-site biopsy. Chin J Clin Obstet Gynecol. 2019;20(02):128–31.
- Perkins RB, Guido RS, Castle PE, Chelmow D, Einstein MH, Garcia F, Huh WK, Kim JJ, Moscicki AB, Nayar R. 2019 ASCCP risk-based management consensus guidelines for abnormal cervical cancer screening tests and cancer precursors. J Low Genit Tract Dis. 2020;24(2):102–31.
- Aarnio R, Wikstrom I, Gustavsson I, Gyllensten U, Olovsson M. Diagnostic excision of the cervix in women over 40 years with human papilloma virus persistency and normal cytology. Eur J Obstet Gynecol Reprod Biol X. 2019;3: 100042.
- Sahlgren H, Elfstrom KM, Lamin H, Carlsten-Thor A, Eklund C, Dillner J, Elfgren K. Colposcopic and histopathologic evaluation of women with HPV persistence exiting an organized screening program. Am J Obstet Gynecol. 2020;222(3):253.e1-253.e8.
- Bizzarri N, Pedone AL, Kucukmetin A, Ratnavelu N, Korompelis P, Carbone V, Fedele C, Bruno M, Vizzielli G, Gallotta V. Protective role of conization before radical hysterectomy in early-stage cervical cancer: a propensity-score matching study. Ann Surg Oncol. 2021;28(7):3585–94.
- Lang L, Jia Y, Duan Z, Wu J, Luo M, Tian P. The role of endocervical curettage in detection and treatment of cervical canal lesions. Histol Histopathol. 2022;37(1):63–8.
- Jing L, Dan W, Zhunan L, Ying X, Yi C. Residual lesions in uterine specimens after loop electrosurgical excision procedure in patients with CIN. Arch Gynecol Obstet. 2018;298(4):805–12.

# **Publisher's Note**

Springer Nature remains neutral with regard to jurisdictional claims in published maps and institutional affiliations.